True Intramural Esophageal Duplication Cyst

Salim Al-Riyami* and Yaqoob Al-Sawafi

Department of Surgery, Armed Forces Hospital, Muscat, Oman

ARTICLE INFO

Article history:

Received: 9 October 2014 Accepted: 5 May 2015

Online:

DOI 10.5001/omj.2015.91

Keywords:

Cysts; Esophageal Cyst; Mediastinum; Thoracic Surgery, Video-Assisted; Endosonography.

ABSTRACT

Esophageal duplication is the second most common site of gastrointestinal duplication and most cases present with complications. These complications include bleeding, infection, dysphagia, and dyspnea. We report an incidental case of a true intramural esophageal duplication cyst in a new military recruit. The patient was diagnosed in Armed Forces Hospital, Oman. The patient came for a pre-recruitment routine check-up, he was found to have a suspicious soft tissue lesion on chest X-ray. He was referred to the thoracic surgeon for further investigations. The investigations included computed tomography and magnetic resonance imaging chest scans, barium swallow, endoscopy and, finally, an endoscopic ultrasound. All workup pointed to a diagnosis of esophageal duplication cyst; therefore, the decision was made to excise the lesion after discussion with the patient about the possible diagnosis and nature of the treatment. The cyst was completely excised thoracoscopically with uneventful recovery. The patient was discharged a few days later and was doing well in subsequent visits to the outpatient department. The histopathological exam confirmed the diagnosis of a true congenital duplication cyst, which was lined by pseudostratified ciliated columnar epithelium overlying double layers of thick bundles of smooth muscle fibers.

astrointestinal tract (GIT) duplication cysts are rare congenital malformations with an unknown incidence.1 The esophagus is the second most common site for gastrointestinal duplication cysts after the jejunum and ileum and represents around 4% of all cases.^{2,3} The usual site is the lower third of the esophagus.² The cyst is either a simple epithelial-lined cyst or a true duplication cyst. These contain muscle and submucosa without epithelial duplication.¹ Most cases of GIT duplication cysts are diagnosed during childhood.² The majority (67%) of adulthood cases are symptomatic.1 The usual presentation of esophageal duplication cyst (EDC) is dysphagia, dyspnea, chest pain, and recurrent chest infections. 1-5 There are reported cases of cysts containing gastric or pancreatic components and these usually present with hemorrhage, hematemesis, or perforation. The risk of malignancy is mentioned in the literature as a rare complication. The standard treatment is surgical excision of all esophageal duplication cysts by either video-assisted thoracoscopic surgery (VATS) or a thoracotomy approach.6

CASE REPORT

A 24-year-old man, with no history of medical or surgical problems, presented to the Armed Forces

Hospital, Oman, as a referral case because of the incidental finding of a mass in his chest X-ray. The patient denied any history of dysphagia, dyspnea, or chest pain.

A physical examination revealed no abnormalities, and his biochemical and hematological markers were all within normal limits. Review of the chest X-ray showed a mediastinal soft tissue mass on the right side of the chest at T8 and T9 [Figure 1]. Therefore, a chest computed tomography (CT) and a magnetic resonance imaging (MRI). The CT scan revealed a posterior mediastinal mass in the right lower onethird of the paraesophageal area. The mass was isodense, mildly-enhancing and inseparable from the wall of the esophagus [Figure 2 and 3]. On the other hand, the MRI showed a well-defined cystic lesion in the right paravertebral region at D7 and D8 vertebral levels inseparable from the wall of the esophagus. The cyst measured 3.7 cm \times 2.3 cm \times 1.5 cm. The lesion was hyperintense on both T1- and T2-weighted images and showed no enhancement after contrast [Figure 4]. A barium swallow test was normal apart from a small impression on the posterior aspect of the lower esophagus [Figure 5]. Esophagoscopy showed smooth impression in the posterior aspect of the lower esophagus. No luminal communication between the esophagus and the cyst was identified. An endoscopic ultrasound revealed

470 SALIM AL-RIYAMI, ET AL.

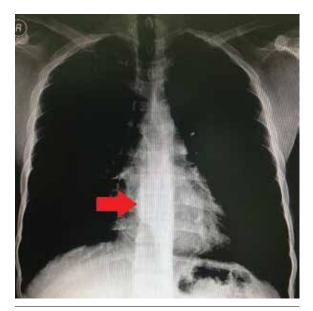

Figure 1: Chest X-ray revealed a mediastinal mass on the right side of the chest at T8 and T9.

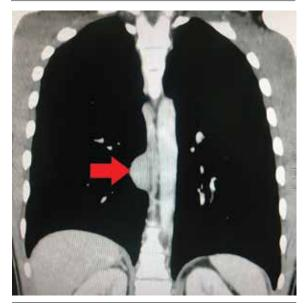

Figure 2: Computed tomography of the chest showing the mediastinal mass.

an intramural esophageal cyst within the lower third of the esophagus. The findings were consistent with a congenital duplication cyst arising from the lower third of the esophagus. Therefore, the patient underwent a VATS excision of this esophageal cyst under general anesthesia, with left-sided double-lumen tube and single lung ventilation [Figures 6, 7, and 8]. The cyst was completely resected, the esophageal muscular layers preserved, and the esophageal mucosal integrity was maintained. The patient had an uneventful recovery after surgery and was discharged after five days. Histopathology examination showed the lining of the cyst wall by

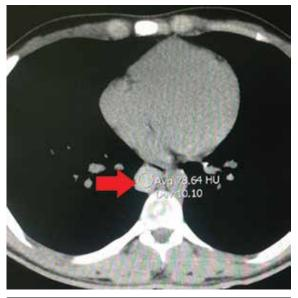

Figure 3: Axial computed tomography of the chest showing the mediastinal mass.

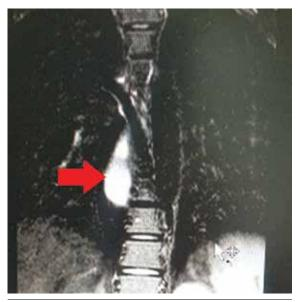

Figure 4: Magnetic resonance imaging of the chest showing the mediastinal mass.

flattened and pseudostratified ciliated columnar epithelium overlying double layers of thick bundles of smooth muscle fibers. This finding supports the diagnosis of developmental esophageal duplication cyst [Figure 9]. The patient remained well on followup visits.

DISCUSSION

Foregut duplications are cystic lesions that develop from the primitive esophagus during embryogenesis between the fourth and eighth week of gestation. However, the etiology of this condition is not fully



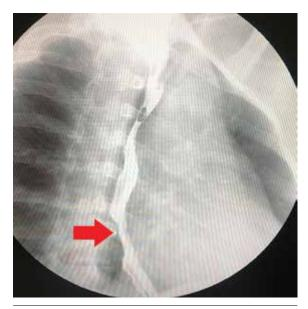

Figure 5: Barium swallow revealed filling defect in the lower third of the esophagus.

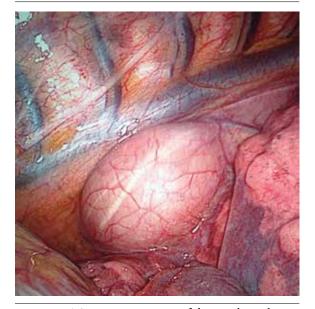

Figure 6: Thoracoscopic view of the esophageal cyst.

understood.⁴ Bronchogenic-type cysts are more common than esophageal duplication cysts and their incidences are around 40–60% and 5–10% of mediastinal cystic lesions, respectively.⁷

The presentation of this condition in adults is usually with complications, but it can also be diagnosed incidentally on routine imaging of the chest. The Whenever a mediastinal mass is suspected, a CT scan should be done to delineate posterior mediastinal lesions and to distinguish between the esophageal or bronchogenic origin of the cyst. Additionally, it is important to differentiate foregut lesions from other mediastinal lesions such as hydatid cysts, Mullerian cysts, bronchogenic cysts, pericardial

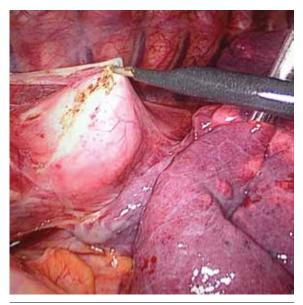

Figure 7: Video-assisted thoracoscopic surgery dissection of the esophageal cyst.

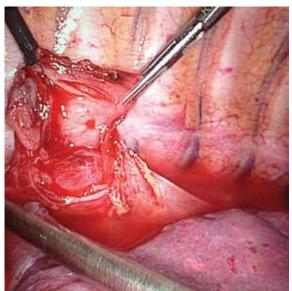

Figure 8: Dissection after aspiration of the cyst.

cysts, or cystic degeneration of mediastinal tumors like leiomyoma of the esophagus.^{3,7} However, when a neurenteric lesion is suspected an MRI would be helpful to detect vertebral and intraspinal anomalies and, therefore, would be the diagnostic investigation of choice. Endoscopic ultrasound (EUS) is also widely used in diagnosing and further characterizing mediastinal masses. EUS is used to differentiate esophageal lesions from bronchogenic lesions in one of three ways; proximity to the esophagus, absence of cartilage, and the presence of a double muscle layer covering the cyst.⁵ Furthermore, EUS is a useful tool for differentiating between cystic and solid esophageal lesions like esophageal leiomyoma, which

472 SALIM AL-RIYAMI, ET AL.

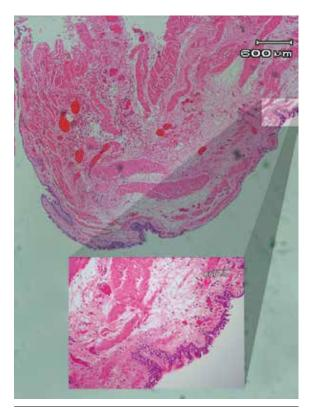

Figure 9: Histological appearance of the cyst wall with the muscle layer.

has almost the same presentation. Barium swallow and esophagoscopy are used as primary investigations for dysphagia, and they can demonstrate esophageal narrowing and sometimes fistula between the cyst and the esophagus. The definitive diagnosis is obtained by the histopathological study of the excised cyst.² Technetium radionuclide scanning done in patients presenting with ulceration, bleeding or anemia may show gastric mucosa in the cyst.

The standard treatment of symptomatic esophageal duplication cysts is surgical excision.⁸ Asymptomatic esophageal duplications can either be watched^{2,3} or excised as they carry the risk of infection and other complications including malignant transformation.^{4,6} Although thoracoscopic excision of these cysts is commonly practiced, open resection is still considered in selected cases.^{2,4} There are also reports of endoscopic fenestration and robotic-assisted excision.^{3,6,9} Three points should be taken care of during surgery; preserving the muscle layers, approximating the edges, preserving the vagal nerve and checking for air leak from the esophageal wall.^{4,8}

The possible complications of surgery may include the possibility of esophageal perforation, leak, injury to the azygous vein, vagal nerve, or sympathetic trunk, and esophageal stenosis or diverticula, and a risk of recurrence in case of incomplete excision.⁴

CONCLUSION

Esophageal duplication cysts are rare. Patients may be found incidentally or present with cyst-related complications such as hemorrhage, perforation, and compression symptoms. CT and in some cases MRI is needed for assessment of the lesion and planning for surgery. Histopathology remains the definitive diagnostic tool of esophageal duplication cyst. Surgical excision of the duplication cyst is the treatment of choice for both symptomatic and asymptomatic cysts.

Disclosure

The authors declared no conflicts of interest.

Acknowledgements

We would like to thank the radiology and pathology departments at the Armed Forces Hospital for their assistance.

REFERENCES

- Mueller DK Esophageal Cysts. Available at http:// emedicine.medscape.com/article/426589-overview. Accessed May 11, 2015.
- 2. Zhang Z, Jin F, Wu H, Tan S, Tian Z, Cui Y. Double esophageal duplication cysts, with ectopic gastric mucosa: a case report. J Cardiothorac Surg 2013;8(1):221.
- Chaudhary V, Rana SS, Sharma V, Sharma AR, Nada R, Gupta R, et al. Esophageal duplication cyst in an adult masquerading as submucosal tumor. Endosc Ultrasound 2013 Jul;2(3):165-167.
- Gupta B, Meher R, Raj A, Agarwal S. Duplication cyst of oesophagus: a case report. J Paediatr Child Health 2010 Mar;46(3):134-135.
- Pisello F, Geraci G, Arnone E, Sciutto A, Modica G, Sciumè C. Acute onset of esophageal duplication cyst in adult. Case report. G Chir 2009 Jan-Feb;30(1-2):17-20.
- Al-Majali RM, Al-Hiari AA, Alaween ZF, Ahmed KK. Mediastinal foregut duplication cyst: A case report. JRMS 2004 Jun;11(1):48-50.
- Parikh DH, Crabbe D, Auldist A, Rothenberg S. Pediatric Thoracic Surgery. Springer Science & Business Media; 2009. p593.
- 8. Takemura M, Yoshida K, Morimura K. Thoracoscopic resection of thoracic esophageal duplication cyst containing ectopic pancreatic tissue in adult. J Cardiothorac Surg 2011;6(1):118.
- Ivekovic H, Jouret-Mourin A, Deprez PH. Endoscopic fenestration of esophageal duplication cysts. Endoscopy. 2012;44(Suppl 2 UCTN):E404–E405.

